CASE REPORT

PEER REVIEWED | OPEN ACCESS

A novel technique for treatment of a pathological fracture in a distal humerus using combined interlocking custom shoulder and elbow arthroplasty

Mohamed Hafez, Ian A. Trail

ABSTRACT

There is no uniform plan for the management of patients with metastatic lesions within the humerus. Any plan has to be tailored to each individual patient due to a variety of factors, including the clinical presentation, stage of disease, general condition, together with the skills and resources of the clinical team. Satisfactory management requires a multidisciplinary team approach, including an orthopedic surgeon, medical oncologist, radiation oncologist, pathologist and other support services. We report a case of a multiple tumor metastasis within the humerus, complicated by a pathological fracture of the distal humerus, treated with a combined ipsilateral shoulder and elbow arthroplasty using a custom interlocking prosthesis. The postoperative course was uneventful and the patient showed excellent functional and clinical improvement.

Keywords: Combined shoulder elbow replacement, Humerus tumors, Pathological fracture

Mohamed Hafez¹, Ian A Trail²

<u>Affiliations:</u> ¹MSc, MRCS, FRCS Upper limb fellow, upper limb unit, Wrightington, Wigan, UK; ²MD FRCS, Consultant upper limb upper limb unit, Wrightington, Wigan, UK.

<u>Corresponding Author:</u> Mohamed Hafez, Abergavenny, United Kingdom, Np7 7eg; Email: Dr_med.hafez@yahoo. com

Received: 26 October 2016 Accepted: 02 January 2017 Published: 08 June 2017

How to cite this article

Hafez M, Trail IA. A novel technique for treatment of a pathological fracture in a distal humerus using combined interlocking custom shoulder and elbow arthroplasty. Edorium J Orthop 2017;3:13–16.

Article ID: 100006O03MH2017

doi:10.5348/003-2017-6-CR-2

INTRODUCTION

Metastatic lesions are the most common malignant neoplasm in bone [1]. According to Clain proximal humerus comes only after femur in the frequency of secondary tumor spread [2]. Breast is the most common primary focus to cause pathological fracture in humerus (35-41%)[3]. It is well documented that the improvement of medical management of primary tumors has resulted in a significant increase in life expectancy.

Patients with metastatic breast cancers have a mean survival of 28 months [1]. The decision whether to proceed with surgery or not is usually made following consultation between the patient, oncologist and surgeon.

The surgical options for treatment of pathological fractures within the distal humerus include open reduction and internal fixation, using compression plate with or without poly methylmethacylate cement (PMMA) or endoprosthetic replacement of the humerus. For proximal humerus metastasis, surgical management includes humeral replacement or forequarter amputation. Humeral replacement has always been criticized as being no more than a spacer than a true articulating construct [1]. There is no doubt, however, that salvage surgeries are more acceptable to patients and the function is markedly superior to amputation.

CASE REPORT

Edorium J Orthop 2017;3:13-16.

www.edoriumjournaloforthopedics.com

A 55-year-old Jehovah's witnesses lady was referred to the senior author (IAT) with a pathological fracture at distal humerus and multiple metastatic lesions of proximal humerus secondary to breast cancer.

Magnetic resonance imaging scan showed a nonunion of a pathological fracture with extensive metastatic involvement of the distal humerus as well as multiple large metastases in the proximal humerus. Following consideration of the history, physical examination, radiographs and discussion with the medical oncologist, the senior author concluded that a combined linked shoulder and elbow arthroplasty was the appropriate treatment option. At the time of surgery, after appropriate preoperative assessment and planning, the patient was anesthetized in a supine position. At the shoulder, a deltopectoral approach was used to insert a hemiarthroplasty. The latter was cemented in situ and the wound closed in layers. The patient was then repositioned in a lateral decubitus and a posterior approach to the elbow and distal humerus undertaken. Following resection of the radial head, the ulna was prepared. After the humeral component was inserted through the distal fragment, this was then secured to the tip of the proximal stem, using a locking mechanism. At that time great care was taken to make sure that the alignment was appropriate. The ulnar component was then cemented in place and the two components of elbow replacement connected. Thereafter, the wound was closed in layers. The implants used were a Depuy custom modified global humeral component, using a shoulder eccentric head and an Acclaim elbow used in a format. Operation time was 2 hours and 5 minutes. No blood transfusion was necessary during or postoperatively. The patient maintaining a hemoglobin level above 8.8 g/dL during her recovery. Postoperatively, the arm was immobilized for three weeks in a splint. Thereafter, active mobilization of the shoulder and elbow was instigated and the patient made an uneventful recovery. During the postoperative phase, she received a course of irradiation to the arm. At the time of review, one year after surgery, she was asymptomatic and her limb maintained an adequate range of motion and function. She had a Constant Score of 76, quick DASH of 18.2, ASES score of 90 and MEPS 80. Radiographs taken showed good position of the prosthesis (Figures 1-4).

DISCUSSION

Metastatic tumors around the elbow are rare [4]. Usually, patients present with either pain or a pathological fracture. The surgical management of

pathological fractures around the elbow is challenging, due to the uncommon nature of the condition and the lack of guidance in literature. The aim of treatment is to achieve pain relief and to restore maximum motion and stability, thus providing a functional upper limb.

With advances in imaging, staging and perioperative oncological management, life expectancy has increased and the debate as to whether salvage or amputate the limb has shifted to the former. Nowadays, reconstruction

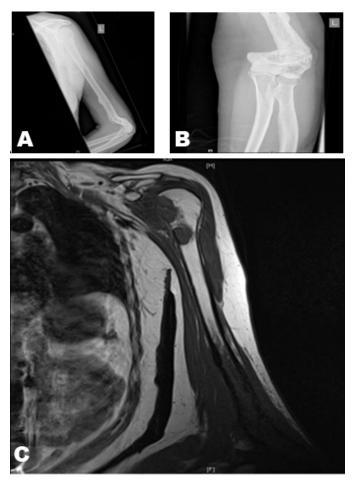

Figure 1: (A, B) Lateral and anteroposterior radiographs of the left elbow showing the fracture. (C) T1 coronal view magnetic resonance imaging scan showing the extensive involvement of distal humerus with multiple metastatic lesions in proximal humerus.

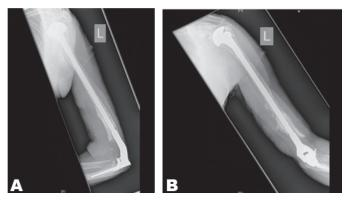

Figure 2: Postoperative lateral and anteroposterior showing the overall alignment of the prosthesis.

Edorium J Orthop 2017;3:13-16. www.edoriumjournaloforthopedics.com

of the upper limb has become the standard treatment for patients with bone tumors. Compared to the other options of elbow reconstruction after bone resection, prosthetic replacement is the option of choice, in that arthrodesis is poorly tolerated and technically demanding, especially after tumor resection, osteoarticular allografts have a high complication rate and excision arthroplasty is rarely an option, due to the large bone gap [5]. For pathological fractures, open reduction and internal fixation is always a valid option, but it has a high nonunion rate [6]. Athwal et al., reported 20 patients after a Coonard Morey elbow replacement, undertaken for tumors of the distal ulnar. Although 18 patients also had perioperative radiotherapy/

chemotherapy, the infection rate was 0%, 45% of patients

experienced ulnar or radial nerve complication after

surgery and local recurrence was 25%. These results

Figure 3: Diagram of the implant used and the locking mechanism (printed with the permission from DePuy Ltd.)

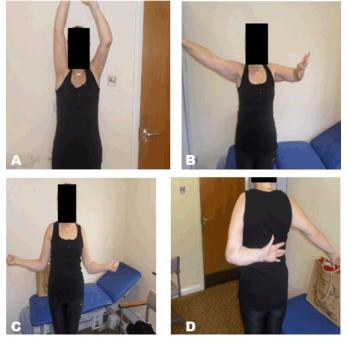

Figure 4: Postoperative range of motion. (A-D) Range of left shoulder flexion, abduction, external and internal rotation respectively.

demonstrated that a total elbow replacement gives good pain relief, preserves function and the oncological and non-oncological complications are comparable to other reconstruction techniques. These results demonstrated that within this clinical scenario, total elbow arthroplasty gives good pain relief.

The linked elbow implant used in this study can compensate for variable degrees of bone loss, although the survival of the implant depends on many factors. According to Shah et al, these would include the overall alignment of the implant, surgical skills, as well as the quality of the patients' bone [7, 8]. Another major factor is the humeral stem length, an increase from 3.5-7 cm has increased the survival by decreasing humeral loosening Trail el al. [8, 9].

The standard method of treatment for the proximal humerus is again to salvage the limb, in that reconstruction following excision of tumors of the proximal humerus gives better function and is more cost effective when compared to amputation [3, 10] Allograft, arthrodesis and endoprosthetic replacement of proximal humerus (EPRPH) have all been used [10].

When comparing the shoulder hemiarthroplasty carried out in our patient with the formal EPRPH, it is of note that the level of bone resection was intraarticular and, as such, neither the rotator cuff nor axillary nerve was compromised. This undoubtedly resulted in improved movement, particularly abduction.

Periprosthetic fracture is the major implant related complication with ipsilateral shoulder and elbow replacements [4, 11].

Many studies have tried to find a solution for this problem. One approach suggested leaving a gap of more than 6 cm between the tips of the prosthesis, [4] another one suggested minimizing this gap [11]. One more study suggested filling the space between the implants with cement [4]. Plausinis et al. studied the mechanics behind these approaches and showed that the gap between the tips of implants whether it was 5-30-60 mm did not affect the stress concentration at the tips of implants. In addition, they also showed that filling the space between the implants with cement did not significantly affect fracture rate, as only 3% of the bending forces were transmitted across the cement [12].

Stress shielding is another complication of arthroplasty that can lead to periprosthetic fractures [11, 13]. The incidence of stress shielding increase with increasing the stiffness of the implant. In our case, although there is an increased risk of developing stress shielding, current radiological evaluation does not show any evidence of progressive cortical thinning or impending fractures.

CONCLUSION

In conclusion, because of the reported high risk of periprosthetic fractures after ipsilateral shoulder and elbow replacement, we used a linked prosthesis, spanning the humerus with an internal strut, allowing function to be maintained.

Author Contributions

Mohamed Hafez – Substantial contributions to conception and design, Acquisition of data, Analysis and interpretation of data, Drafting the article, Revising it critically for important intellectual content, Final approval of the version to be published

Ian A. Trail – Analysis and interpretation of data, Revising it critically for important intellectual content, Final approval of the version to be published

Guarantor

The corresponding author is the guarantor of submission.

Conflict of Interest

Authors declare no conflict of interest.

Copyright

© 2017 Mohamed Hafez et al. This article is distributed under the terms of Creative Commons Attribution License which permits unrestricted use, distribution and reproduction in any medium provided the original author(s) and original publisher are properly credited. Please see the copyright policy on the journal website for more information.

REFERENCES

- 1. Bashore CJ, Temple HT. Management of metastatic lesions of the humerus. Orthop Clin North Am 2000 Oct;31(4):597–609.
- 2. Clain A. Secondary malignant disease of bone. Br J Cancer 1965 Mar;19:15–29.
- 3. Grimer RJ, Carter SR, Pynsent PB. The costeffectiveness of limb salvage for bone tumours. J Bone Joint Surg Br 1997 Jul;79(4):558–61.

- 4. Gill DR, Cofield RH, Morrey BF. Ipsilateral total shoulder and elbow arthroplasties in patients who have rheumatoid arthritis. J Bone Joint Surg Am 1999 Aug;81(8):1128–37.
- 5. Athwal GS, Chin PY, Adams RA, Morrey BF. Coonrad-Morrey total elbow arthroplasty for tumours of the distal humerus and elbow. J Bone Joint Surg Br 2005 Oct;87(10):1369–74.
- 6. Mansat P, Bonnevialle N. Fractures of the distal humerus: Total elbow arhroplasty. In: Stanley D, Trail I, editors. Operative Elbow Surgery. 1ed. London: Churchil livingstone; 2012.
- 7. Shah BM, Trail IA, Nuttall D, Stanley JK. The effect of epidemiologic and intraoperative factors on survival of the standard Souter-Strathclyde total elbow arthroplasty. J Arthroplasty 2000 Dec;15(8):994–8.
- 8. Trail I. Total elbow arthroplasty. In: Stanley D, Trail I, editors. Operative Elbow Surgery. 1ed. London: Churchil livingstone; 2012.
- 9. Trail LA, Nuttall D, Stanley JK. Comparison of survivorship between standard and long-stem souterstrathclyde total elbow arthroplasty. J Shoulder Elbow Surg 2002 Jul-Aug;11(4):373–6.
- Kumar D, Grimer RJ, Abudu A, Carter SR, Tillman RM. Endoprosthetic replacement of the proximal humerus: Long-term results. J Bone Joint Surg Br 2003 Jul;85(5):717–22.
- 11. McConkey MO, Baslaim AM, Regan WD. Case reports: Ipsilateral shoulder and elbow arthroplasty using custom interlocking prostheses. Clin Orthop Relat Res 2008 Oct;466(10):2548–51.
- 12. Plausinis D, Greaves C, Regan WD, Oxland TR. Ipsilateral shoulder and elbow replacements: On the risk of periprosthetic fracture. Clin Biomech (Bristol, Avon) 2005 Dec;20(10):1055–63.
- 13. Nagels J, Stokdijk M, Rozing PM. Stress shielding and bone resorption in shoulder arthroplasty. J Shoulder Elbow Surg 2003 Jan–Feb;12(1):35–9.





